Mageneingang



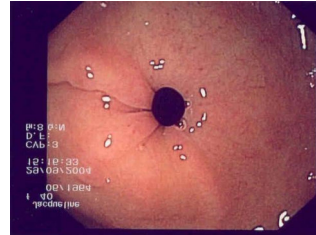

Magenausgang



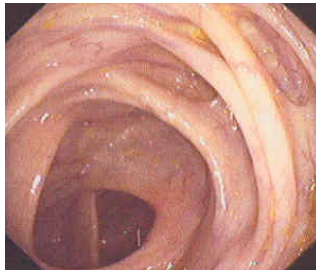

Colon asc.



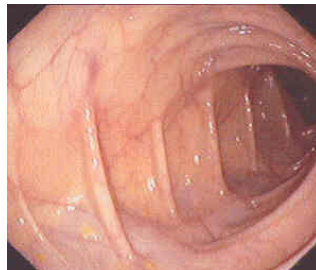

Colon transv.



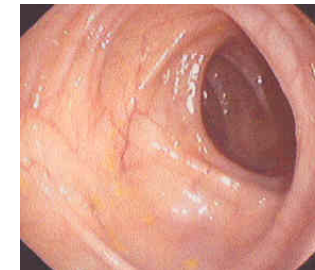

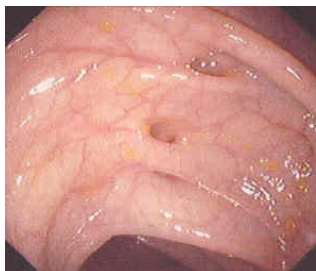

Sigma-Divertikel



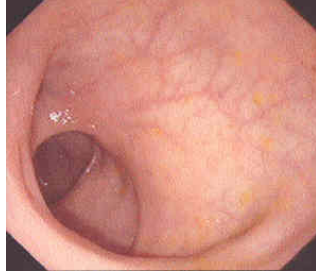

Rectum



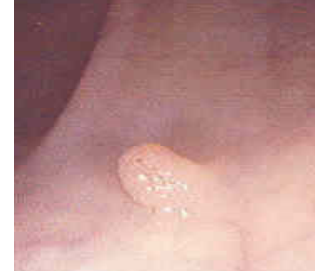

Polyp



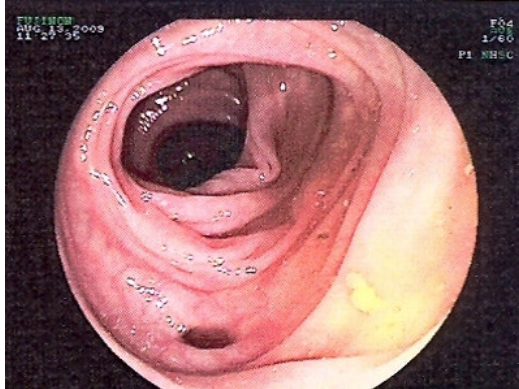

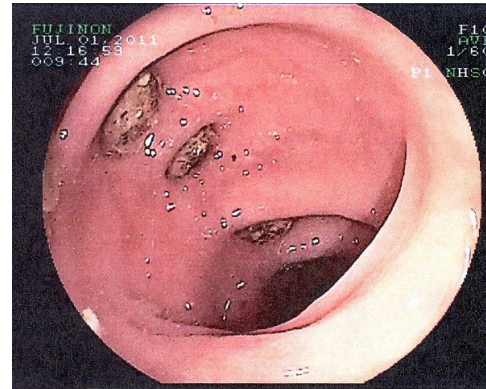

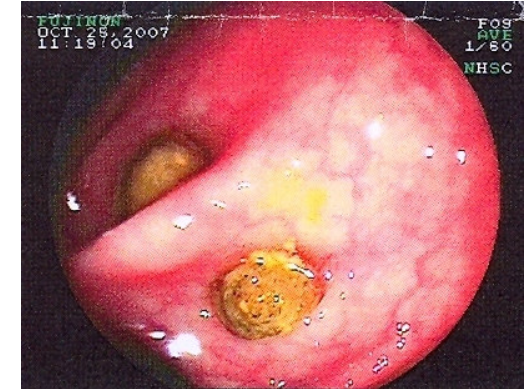

Divertikuloze links

